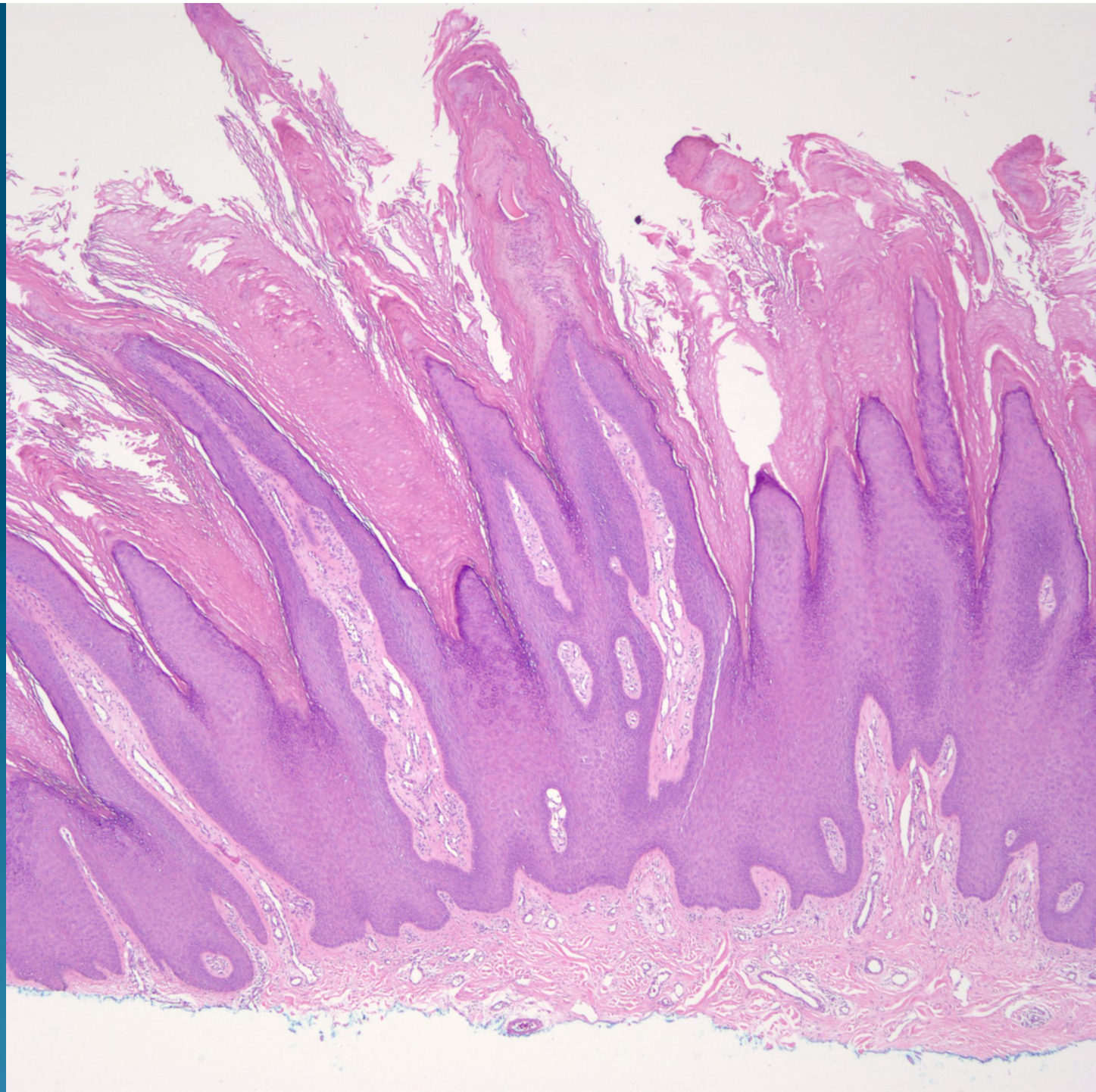
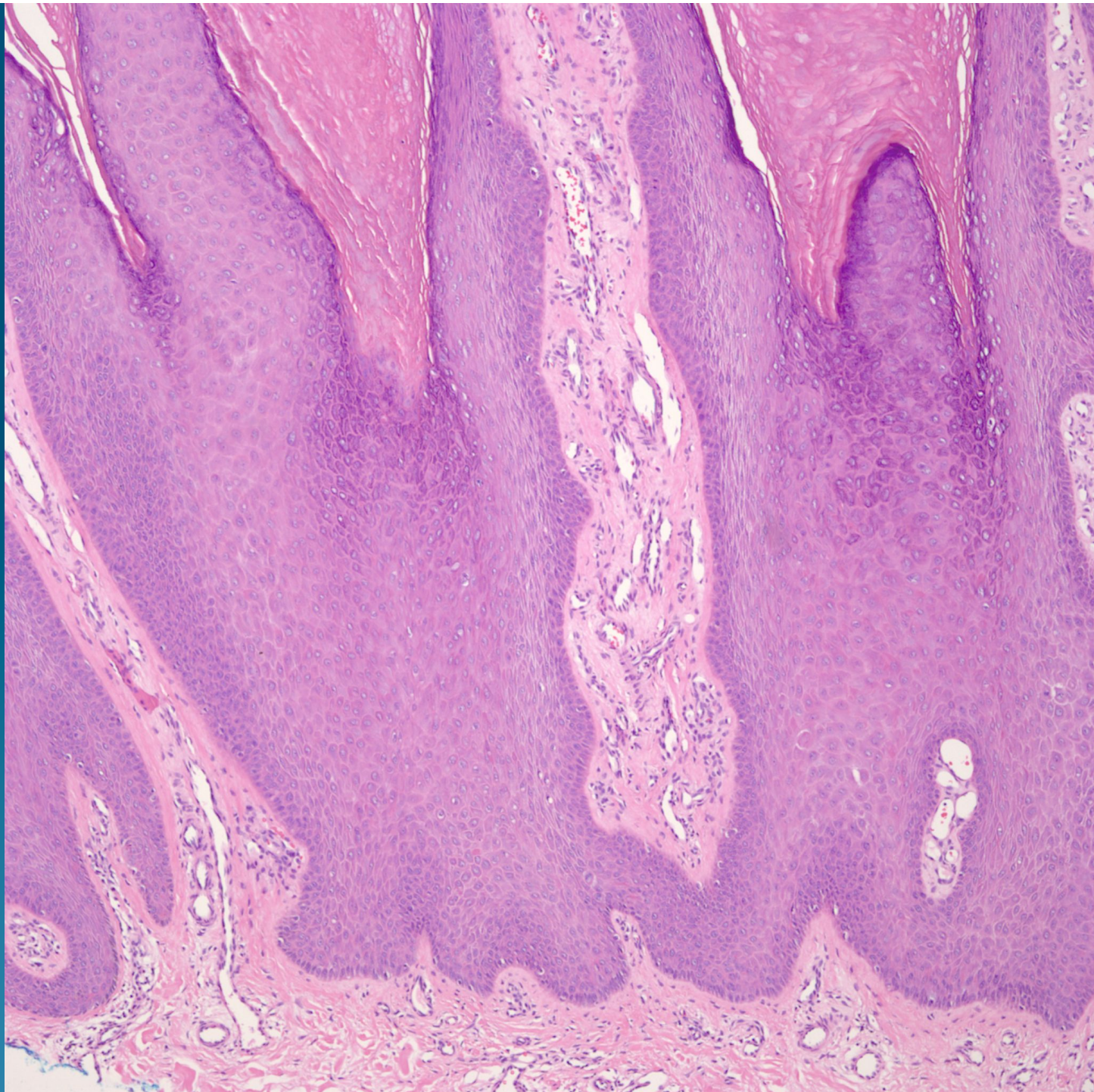
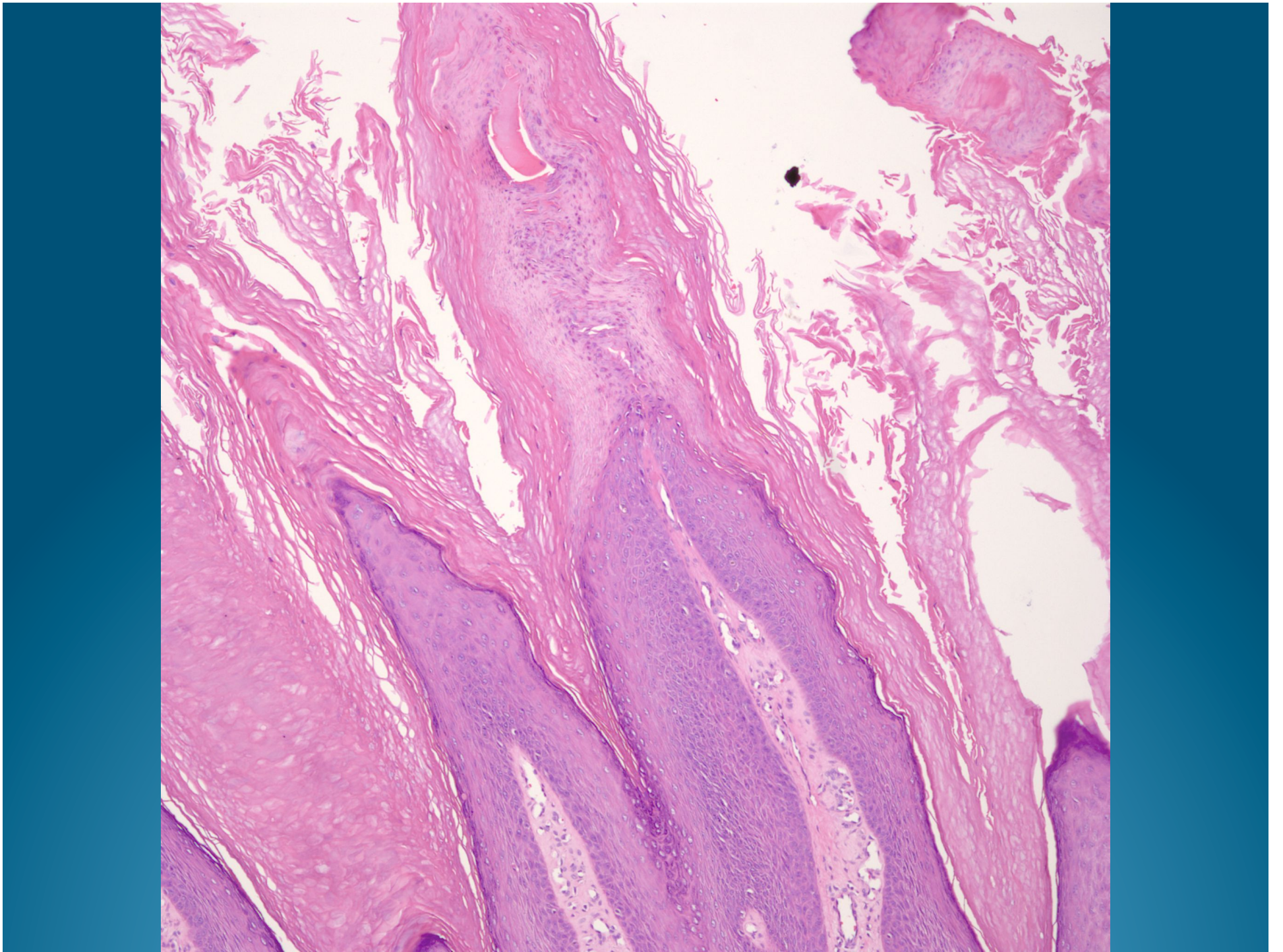
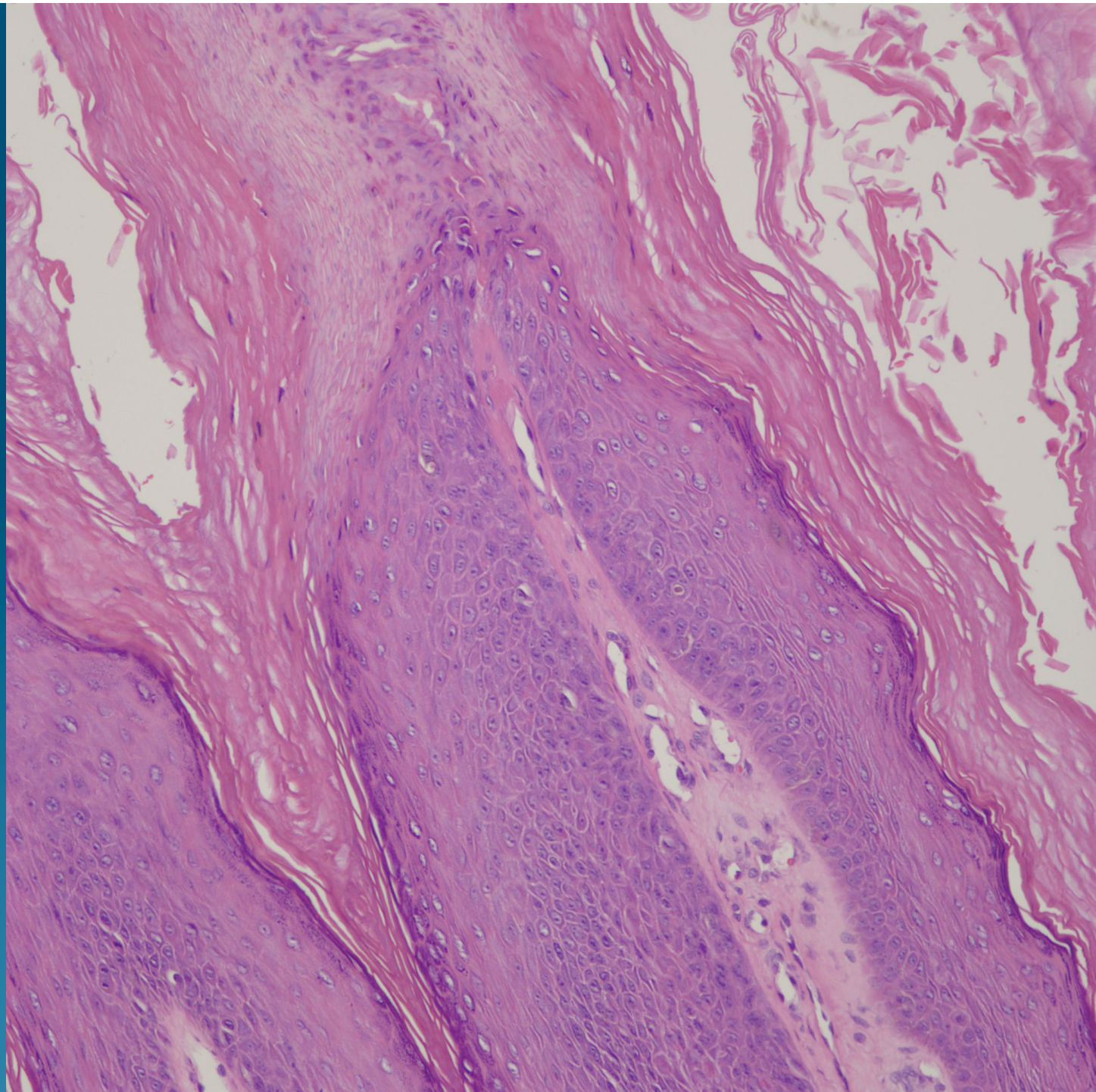








What is the best diagnosis?

- A. Squamous Cell Carcinoma
- B. Verrucous Carcinoma
- C. Verruca Vulgaris
- D. Epidermodysplasia verruciformis
- E. Keratoacanthoma

Verruca Vulgaris

Pearls



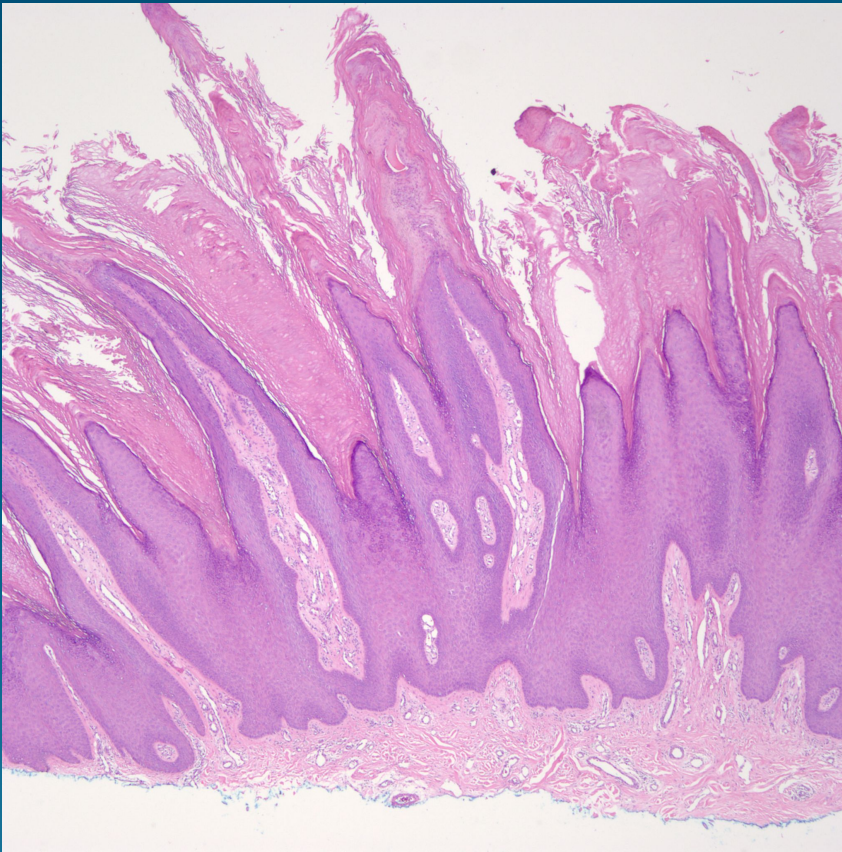

- Papillary projections with inward bending of rete ridges
- Columns of parakeratosis
- Scattered koilocytes and variable hypergranular zone
- Capillary tortuosity in papillary dermis
- Flattened base-no invasive pushing border